



Asian Journal of Science and Technology Vol. 07, Issue, 09, pp.3518-3520, September, 2016

RESEARCH ARTICLE

PRESENCE OF BOTH ANAEMIA AND EOSINOPHILIA IN THE EARLY STAGE OF HOOKWORM INFECTION INOURSTUDY –ANEXTREMELY IMPORTANTFINDING

*Govindarajalu Ganesan

Department of General Surgery, Indira Gandhi Medical College and Research Institute, Puducherry-605009

ARTICLE INFO

Article History:

Received 28th June, 2016 Received in revised form 16th July, 2016 Accepted 24th August, 2016 Published online 30th September, 2016

Key words:

Mildanaemia, Eosinophilia, Early stage of hookworm infection, Upper gastro-intestinal endoscopy.

ABSTRACT

Objective: Many studies have shown the presence of anaemia in hookworm infection. Many studies have also shown the presence of eosinophilia in hookworm infection. But so far detailed study was not done to know about the occurrence of bothanaemia and eosinophiliain patients with early stage of hookworm infection found while doing upper gastro-intestinal endoscopy. Hence adetailed study was done to know about the occurrence of both anaemia and eosinophiliain patients with early stage of hookworm infection found while doing upper gastro-intestinal endoscopy.

Methods: A study of 1137 patients who had under gone upper gastro-intestinal endoscopy for a period of four years and eight months from May 2009 to December2013 was carried out. In each of these 1137 patients, the first and second part of duodenum were carefully examined to find out the presence of hookworms. In all the patients found to have hookworm sin duodenum, investigations were done to know about the presence or absence of anaemia and the presence or absence of eosinophilia. The results were found as given below.

Results: Out of these 1137patients, 14 patients found to have hookworms in duodenum while doing upper gastro-intestinal endoscopy were taken into consideration for our study. Out of these14 patients with hookworms in duodenum, 9 patients hadanaemia and 6 of these 9 patients were found to have mild anaemia indicatingearly stage of hookworm infection. Out of these 6 patients with mild anaemia in early stage of hookworm infection, 4patientsalsohad eosinophilia.

Conclusion: Four patients with mild anaemia in the early stage of hookworm infection also had eosinophilia. Hence in addition to mild anaemia in the early stage of hookworm infection eosinophilia is another important indicator of hookworm infection.

Copyright©2016, Govindarajalu Ganesan. This is an open access article distributed under the Creative Commons Attribution License, which permits unrestricted use, distribution, and reproduction in any medium, provided the original work is properly cited.

INTRODUCTION

Many studies have shown the presence of anaemia in hookworm infection (1to5, 7to9, 11, 13,14, 22, 24). Many studies have also shown the presence of eosinophilia in hookworm infection (10to23). But so far detailed study was not done to know about the occurence of both anaemia and eosinophiliain patients with early stage of hookworm infection found while doing upper gastro-intestinal endoscopy. Hence adetailed study was done to know about theoccurence of bothanaemia and eosinophilia in patients with early stage of hookworm infection found while doing upper gastro-intestinal endoscopy.

MATERIALS AND METHODS

This study was conducted in the department of general surgery, Aarupadai Veedu Medical College and Hospital, Puducherry. A study of 1137 patients who had undergone

*Corresponding author: Govindarajalu Ganesan

Department of General Surgery, Indira Gandhi Medical College and Research Institute, Puducherry-605009

upper gastro-intestinal endoscopy for a period of four years and eight months from May 2009 to December 2013 was carried out. In each of these 1137 patients, the first and second part of duodenum were carefully examined to find out the presence of hookworms. In all the patients found to have hookworms in duodenum, investigations were done to know about the presence or absence of an aemia and the presence or absence of eosinophilia. Anaemia is defined haemoglobin<12g/dl or 12g% in women and haemoglobin< 13g/dl or13g% in men. Mild anaemia is taken ashaemoglobin 10to12g/dl or g%, moderate anaemia is taken ashaemoglobin 7to10g/dl or g% and severe anaemia is taken ashaemoglobin<7g/dl or g%. Eosinophilia is defined as eosinophils>or =500cells/cu.mm (17). Severe eosinophilia is defined aseosinophils> 1000cells/cu.mm (6). The results were found as given below.

RESULTS

1. Out of these 1137 patients, 14 patients found to have hookworms in duodenum while doing upper gastro-intestinal endoscopy were taken into consideration for our study.

- Out of these 14 patients with hookworms in duodenum,
 patients had anaemia and 6 of these 9 patients were found to have mild anaemia indicating early stage of hookworm infection.
- 3. Out of these 6 patients with mild anaemiain the early stage of hookworm infection, 4 patients also had eosinophilia.

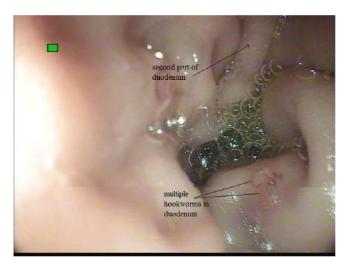

Fig. 1. Multiple hookworms in duodenumin apatient mild anaemia (haemoglobin 11.7 g %) and with severe eosinophilia (absolute eosinophil count – 1248 cells/cu.mm)

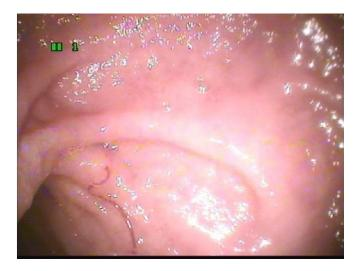

Fig. 2. Single hookworm in duodenum in apatient with its benthead and S-shaped appearance with mildanaemia (haemoglobin 11.7 g %) and with eosinophilia (absoluteeosinophil count– 870 cells/cu.mm)

DISCUSSION

Mildanaemia with eosinophilia in the early stage of hookworm infection [4patients]

- 1. Outof the 4patients with mild anaemia with eosinophilia in the early stage of hookworm infection in our study, one patient had mild anaemia (haemoglobin11.2 g %) and also had mildeosinophilia (absoluteeosinophil count- 500cells/cu.mm).
- 2. Anotherpatient had mild anaemia (haemoglobin10.4 g %) and also had mild eosinophilia (absoluteeosinophil count–500cells/cu.mm).

- 3. The third patient had mild anaemia (haemoglobin 11.7g %) and also had severe eosinophilia (absoluteeosinophil count– 1248cells/cu.mm).
- 4. Multiple hookworms in duodenum with mildanaemia (haemoglobin11.7g %) and severe eosinophilia [absolute eosinophil count 1248cells/cu.mm)] seen in this patient is shown in Fig 1.
- 5. The fourth patient had mild anaemia (haemoglobin 11.7 g %) and also had eosinophilia (absoluteeosinophil count– 870cells/cu.mm).
- 6. Single hookworm in duodenum with mild anaemia (haemoglobin 11.7 g %) and eosinophilia [absoluteeosinophil count 870cells/cu.mm] seen in this patient is shown in Fig. 2.
- 7. The hookworm in duodenum is identified by its bent head which looks like a hook (Fig. 2) and by its S-shaped appearance (4) (Fig. 2).
- 8. Hence mild anaemiais an important indicator of early stage of hookworm infection.
- Eosinophiliais another important indicator of hookworm infection as seen in our study.
- 10. Henceuppergastro-intestinal endoscopy should alwaysbe done in all patients with eosinophilia even when there is mild anaemia to confirm the presence of hookworms in tropical and subtropical countries.

Conclusion

- Fourpatients with mild anaemia in the early stage of hookworm infection also had eosinophiliain our study.
- Mildanaemiaisan important indicator of early stage of hookworm infection.
- In addition to mild anaemia in the early stage of hookworm infection eosinophilia is another important indicator of hookworm infectionas seen in our study.
- Hence upper gastro-intestinal endoscopy should always done in all patients with eosinophilia even when there is mild anaemiato confirm the presence of hookworms in tropical and subtropical countries.

Acknowledgement

The author sincerely thanks the staff nurses Shenbaghaprabha and Nithya who were assisting the author while doing endoscopy and and the staff nurses A.K.Selvi and Nithya for their immense help rendered to the author while conducting this work. The author acknowledges the immense help received from the scholars whose articles are cited and included in references of this manuscript. The author is also grateful to authors / editors / publishers of all those articles, journals and books from where the literature for this article has been reviewed and discussed.

REFERENCES

Rodríguez, A., Pozo, E., Fernández, R., Amo, J., Nozal. T 2013. Hookworm disease as a cause of iron deficiency anemia in the prison population. *Rev. Esp. Sanid. Penit.*, 15: 63-65

AnjumSaeed, Huma Arshad Cheema, ArshadAlvi, Hassan Suleman. 2008. Hookworm infestation in children

- presenting with malena -case series, *Pak. J. Med. Res.*, Oct Dec, 47(4)):98-100
- Basset, D., Rullier, P., Segalas, F., Sasso, M. 2010. Hookworm discovered in a patient presenting with severe iron-deficiency anemia, *Med, Trop, (Mars)*. Apr; 70(2):203-4
- Cedrón-Cheng, H., Ortiz, C. 2011. Hookworm Infestation Diagnosed by Capsule Endoscopy. *J. Gastroint. Dig. Syst.*, S1:003. doi: 10.4172/2161-069X.S1-003
- Chen, J.M., Zhang, X.M., Wang, L.J., Chen, Y., Du, Q., Cai, J.T. 2012. Overt gastrointestinal bleeding because of hookworm infection. *Asian Pac. J. Trop. Med.*, Apr; 5(4):331-2.
- Heukelbach, J., Poggensee, G., Winter, B., Wilcke, T., Kerr-Pontes, L.R., Feldmeier, H. 2005. Leukocytosis, and blood eosinophilia in a polyparasitised population in north-eastern Brazil. *Trans. R. Soc. Trop. Med. Hyg.*, 2006 Jan; 100(1):32-40. Epub 2005 Sep 23.
- Hyun, H.J., Kim, E.M., Park, S.Y., Jung, J.O., Chai, J.Y., Hong, S.T. 2010. A case of severe anemia by Necatoramericanus infection in Korea. *J. Korean, Med. Sci.*, Dec;25(12):1802-4.
- Kalli, T., Karamanolis, G., Triantafyllou, K. 2011. Hookworm infection detected by capsule endoscopy in a young man with iron deficiency. Clin. Gastroenterol Hepatol., Apr; 9(4):e33
- Kato, T., Kamoi, R., Iida, M., Kihara, T. 1997. Endoscopic diagnosis of hookworm disease of the duodenum, *J. Clin. Gastroenterol.*, Mar; 24(2):100-102
- Kucik, C.J., Martin, G.L., Sortor BV. 2004. Common intestinal parasites. Am Fam Physician., Mar 1; 69(5):1161-8
- Kuo, Y.C., Chang, C.W., Chen, C.J., Wang, T.E., Chang, W.H., Shih, S.C. 2010. Endoscopic Diagnosis of Hookworm Infection That Caused Anemia in an Elderly Person. *International Journal of Gerontology*, 4(4): 199-201
- Lawn, S.D., Grant, A.D., Wright, S.G. 2003. Case reports: acute hookworm infection: an unusual cause of profuse watery diarrhoea in returned travelers, *Trans R Soc Trop Med Hyg.*, Jul-Aug;97(4):414-5.
- Lee, T.H., Yang, J.C., Lin, J.T., Lu, S.C. and Wang, T.H. 1994. Hookworm Infection Diagnosed by Upper Gastrointestinal Endoscopy: —Report of Two Cases with Review of the Literature—. *Digestive Endoscopy*, 1994 6(1): 66–72

- Li, Z.S., Liao, Z., Ye, P., Wu, R.P. 2007. Dancing hookworm in the small bowel detected by capsule endoscopy: a synthesized video. *Endoscopy*, Feb; 39Suppl 1:E97. Epub 2007 Apr 18.
- Maxwell, C., Hussain, R., Nutman, T.B., Poindexter, R.W., Little, M.D., Schad, G.A., Ottesen, E.A. 1987. The clinical and immunologic responses of normal human volunteers to low dose hookworm (Necatoramericanus) infection. *Am J Trop Med Hyg.*, Jul;37(1):126-34.
- McSorley, H. J. and Loukas, A. 2010. The immunology of human hookworm infections. *Parasite immunology*, *32*(8), 549-559.
- Meltzer, E., Percik, R., Shatzkes, J., Sidi, Y., Schwartz, E. 2008. Eosinophilia among returning travelers: a practical approach, *Am J Trop Med Hyg.*, May;78(5):702-9.
- Nutman, T.B., Ottesen, E.A., Ieng, S., Samuels, J., Kimball,
 E., Lutkoski, M., Zierdt, W.S., Gam, A., Neva, F.A. 1987.
 Eosinophilia in Southeast Asian refugees: evaluation at a referral center. *J Infect Dis.*, Feb; 155(2):309-
- Triteeraprapab, S., Nuchprayoon, I. 1998. Eosinophilia, anemia and parasitism in a rural region of northwest Thailand. *Southeast Asian J Trop Med Public Health*, Sep; 29(3): 584-90.
- Verboeket, S.O., van den Berk, G.E., Arends, J.E., van Dam A.P., Peringa, J., Jansen, R.R. 2013. Hookworm with hypereosinophilia: atypical presentation of a typical disease. *J Travel Med.*, Jul-Aug; 20(4):265-7
- Wang, C.H., Lee, S.C., Huang, S.S., Chang, L.C. 2011. Hookworm infection in a healthy adult that manifested as severe eosinphilia and diarrhea. *J MicrobiolImmunol Infect*. Dec; 44(6):484-7. Epub 2011 May 23.
- Wu, K.L., Chuah, S.K., Hsu, C.C., Chiu, K.W., Chiu, Y.C., Changchien, C.S. 2002. Endoscopic Diagnosis of Hookworm Disease of the Duodenum: A Case Report. *J Intern Med Taiwan*, 13:27-30.
- Yan, S.L., Chu, Y.C. 2007. Hookworm infestation of the small intestine Endoscopy, 39: E162±163
- Zaher, T. I., Emara, M. H., Darweish, E., Abdul-Fattah, M., Bihery, A. S., Refaey, M. M., &Radwan, M. I. Detection of Parasites During Upper Gastrointestinal Endoscopic Procedures. *Afro-Egypt J Infect Endem Dis.*, 2012; 2 (2): 62-68.
